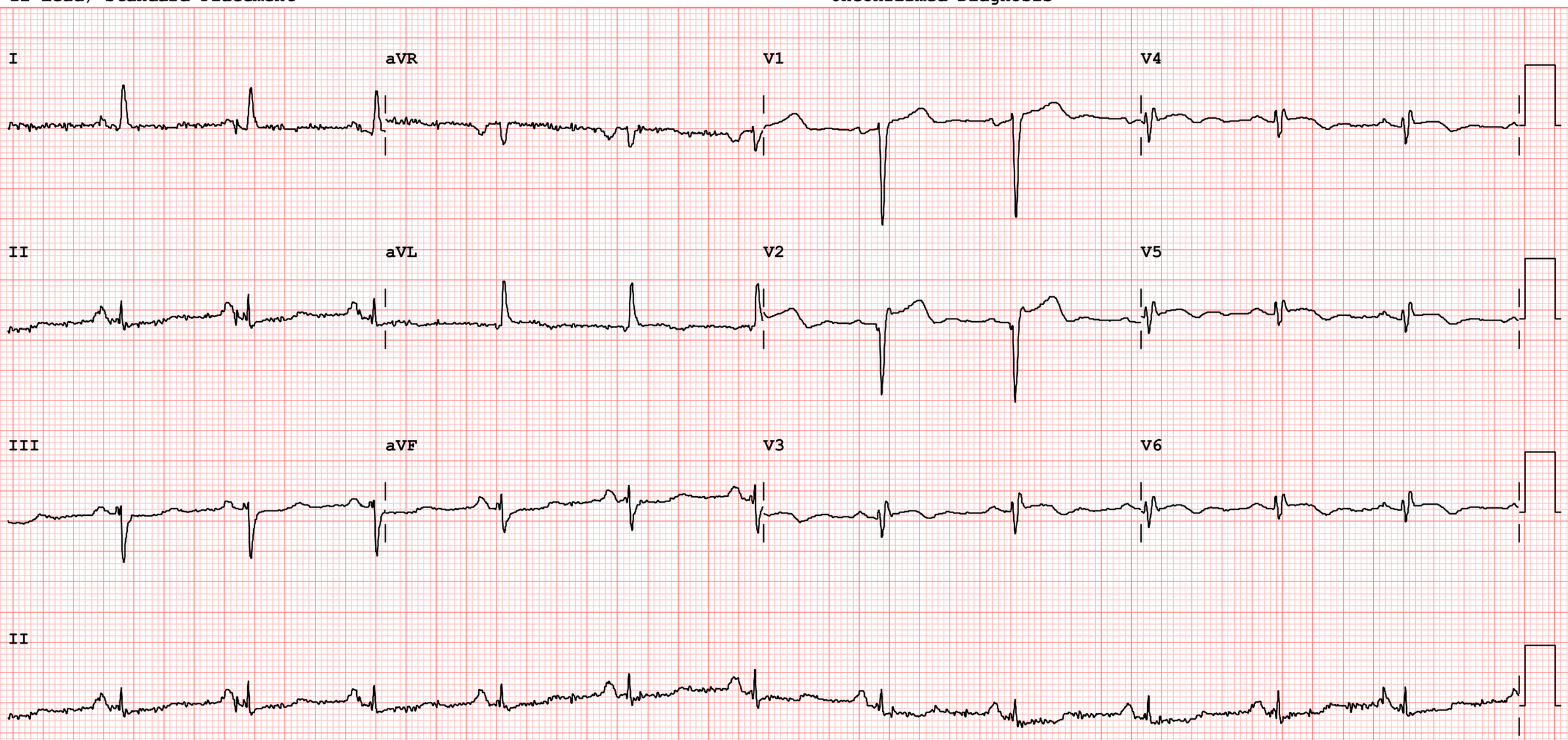
PANTAGANTI JAGADESHWAR 23/04/2021 11:56:20

57 Years Male SRINIVASA HEART CENTRE,HNK,WGL.

Rate	71	. SINUS RHYTHM	normal P axis, V-rate 50- 99
RR	845	. CONSIDER RIGHT ATRIAL ENLARGEMENT	P >0.24mV limb lead
PR	149	. PROBABLE ANTEROSEPTAL INFARCT, RECENT	Q, ST>0.15mV, T neg, V1-V2
QRSD	114	. LATERAL LEADS ARE ALSO INVOLVED	lat Q or ST-T abnormalities
QT	351		
QTcB	382		
QTcF	371		
--AXIS--			
P	62		
QRS	-28		
T			

- ABNORMAL ECG -

12 Lead; Standard Placement Unconfirmed Diagnosis



Device: Speed: 25 mm/sec Limb: 10 mm/mV Chest: 10.0 mm/mV F 60~ 0.15-150 Hz 100B CL P?